# Lumbar Spine Anatomy

## Introduction

# Physical Therapy in Merrick and Amityville for Lower Back



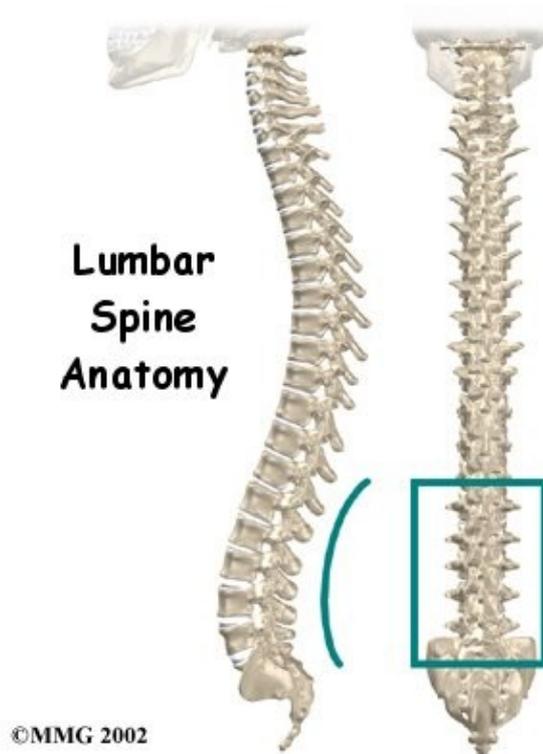

**Welcome to Summit Physical Therapy's patient resource about Lumbar Spine problems.**

Knowing the main parts of your low back and how these parts work is important as you learn to care for your back problem.

Two common anatomic terms are useful as they relate to the low back. The term anterior refers to the front of the spine. The term posterior refers to the back of the spine. The section of the spine that makes up the low back is called the lumbar spine. The front of the low back is therefore called the anterior lumbar area. The back of the lower spine is called the posterior lumbar area.

**This article gives a general overview of the anatomy of the low back. It should help you understand:**

- what parts make up the low back
- how these parts work

Hear from some of our patients who we treated for **Back Pain**

“ If you need physical therapy, I highly recommend this practice. Â Office staff will check your insurance coverage, advise out of pocket costs, do anything to help you over the health ins hurdles. Â ... ”

“ If you need physical therapy, I highly recommend this practice. Â Office staff will check your insurance coverage, advise out of pocket costs, do anything to help you over the health ins hurdles. Â Graham, the owner, has a ton of PT experience, takes a personal interest in his patients and hires great PTs. Â He helped me with next steps for my back problems. Very happy with the care & support I receive here. ”

Ginny M

Merrick, NY

[View all yelp reviews](#)

•

“ I had used Summit PT in the past after knee surgery. Very helpful got me on my way and back in form quickly. I recently injured my back, had to see an MD to move on to PT, I was doing PT twice a week... ”

“ I had used Summit PT in the past after knee surgery. Very helpful got me on my way and back in form quickly. I recently injured my back, had to see an MD to move on to PT, I was doing PT twice a week with this issue. They were knowledgeable and direct, I knew I was in good hands. Just followed the advice over the period of time and came out the other side in good form. They also educated me to protect from future similar injuries. ”

Peter C

Merrick, NY

[View all google reviews](#)

•

“ very efficient, professional and friendly staff. I was effectively treated for sciatica and taught basic stretches to keep my pain away. ”

“ very efficient, professional and friendly staff. I was effectively treated for sciatica and taught basic stretches to keep my pain away. ”

Marietta C

Merrick, NY

[View all google reviews](#)

•

“ For someone with multi-segmental disc disease, lower back pain and various orthopedic problems over the years, I was genuinely surprised that physical therapy could provide any relief at all, but it... ”

“ For someone with multi-segmental disc disease, lower back pain and various orthopedic problems over the years, I was genuinely surprised that physical therapy could provide any relief at all, but it did just that, largely because of the intelligent, directed treatment I received from Graham and his cohorts at Summit Physical Therapy. When my treatment ended, much of my pain was gone. I also took with me an exercise program that I have followed religiously ever since to great benefit. Graham himself, besides providing treatment and devising treatment programs, is also an excellent, knowledgeable teacher, who uses models to explain the workings of the body to you. Because I was going to continue on my own, it was important to know what works, what does not, and why. I (quite obviously) was very pleased with the treatment I received from Graham and his colleagues at Summit, so much so that I came to look forward to my sessions there. I recommend them to you very highly. ”

John S  
Merrick, NY  
[View all google reviews](#)

•

“ For someone with multi-segmental disc disease, lower back pain and various orthopedic problems over the years, I was genuinely surprised that physical therapy could provide any relief at all, but it... ”

“ For someone with multi-segmental disc disease, lower back pain and various orthopedic problems over the years, I was genuinely surprised that physical therapy could provide any relief at all, but it did just that, largely because of the intelligent, directed treatment I received from Graham and his cohorts at Summit Physical Therapy. When my treatment ended, much of my pain was gone. I also took with me an exercise program that I have followed religiously ever since to great benefit. Graham himself, besides providing treatment and devising treatment programs, is also an excellent, knowledgeable teacher, who uses models to explain the workings of the body to you. Because I was going to continue on my own, it was important to know what works, what does not, and why. I (quite obviously) was very pleased with the treatment I received from Graham and his colleagues at Summit, so much so that I came to look forward to my sessions there. I recommend them to you very highly. ”

John S  
Merrick, NY  
[View all google reviews](#)

•

“ I highly recommend Summit Physical Therapy. It is an exceptional facility with knowledgeable, caring and attentive staff. The physical therapists and assistants are committed to making the most of... ”

“ I highly recommend Summit Physical Therapy. It is an exceptional facility with knowledgeable, caring and attentive staff. The physical therapists and assistants are committed to making the most of your time during sessions. 10/10!! ”

Mary A  
Merrick, NY  
[View all google reviews](#)

•

•

## **Important Structures**



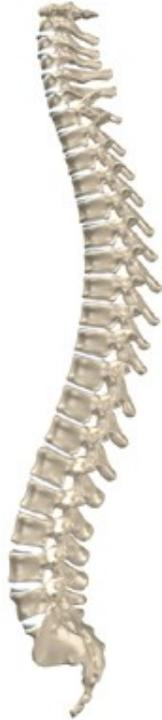

©MMG 2002

### The important parts of the lumbar spine

#### include:

- bones and joints
- nerves
- connective tissues
- muscles
- spinal segments

This section highlights important structures in each category.

#### Bones and Joints

The human spine is made up of 24 spinal bones, called *vertebrae*. Vertebrae are stacked on top of one another to form the spinal column. The spinal column is the body's main upright support.

From the side, the spine forms three curves. The neck, called the *cervical spine*, curves slightly inward. The middle back, or *thoracic spine*, curves outward. The outward curve of the thoracic spine is called *kyphosis*. The low back, also called the *lumbar spine*, curves slightly inward. An inward curve of the spine is called *lordosis*.

## Three Curves in Spine



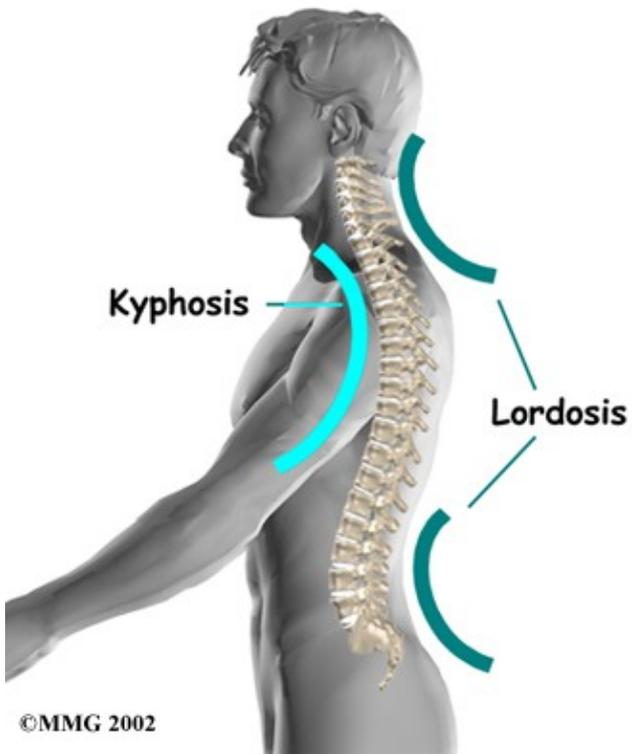

The lumbar spine is made up of the lower five vertebrae. Doctors often refer to these vertebrae as L1 to L5. The lowest vertebra of the lumbar spine, L5, connects to the top of the *sacrum*, a triangular bone at the base of the spine that fits between the two pelvic bones. Some people have an extra, or sixth, lumbar vertebra. This condition doesn't usually cause any particular problems.

## Lower Vertebrae

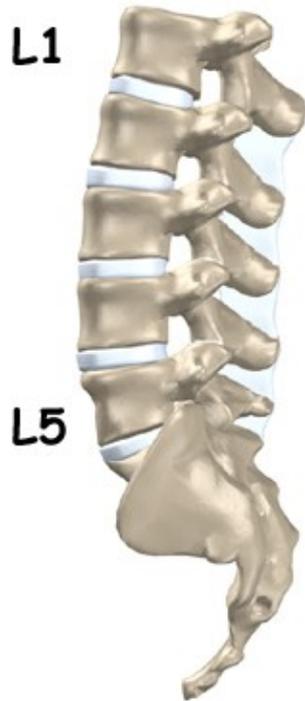

©MMG 2002

Each vertebra is formed by a round block of bone, called a *vertebral body*. The lumbar vertebral bodies are taller and bulkier compared to the rest of the spine. This is partly because the low back has to withstand pressure from body weight and from movements such as lifting, carrying, and twisting. Also, large and powerful muscles attaching on or near the lumbar spine place extra force on the lumbar vertebral bodies.

A bony ring attaches to the back of each vertebral body. This ring has two parts. Two *pedicle bones* connect directly to the back of the vertebral body. Two *lamina bones* join the pedicles to complete the ring. The lamina bones form the outer rim of the bony ring. When the vertebrae are stacked on top of each other, the bony rings form a hollow tube that surrounds the spinal cord and nerves. The laminae provide a protective roof over these nerve tissues.

## Bony Ring

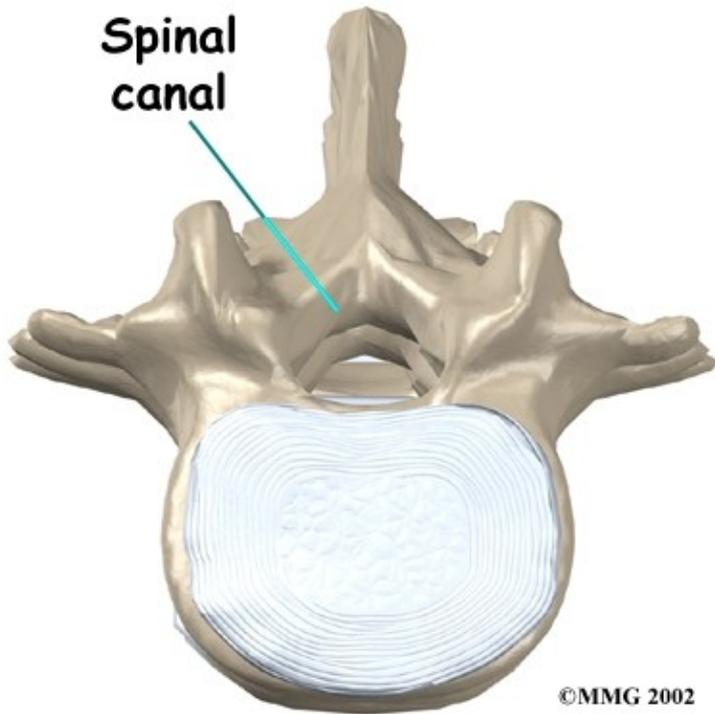

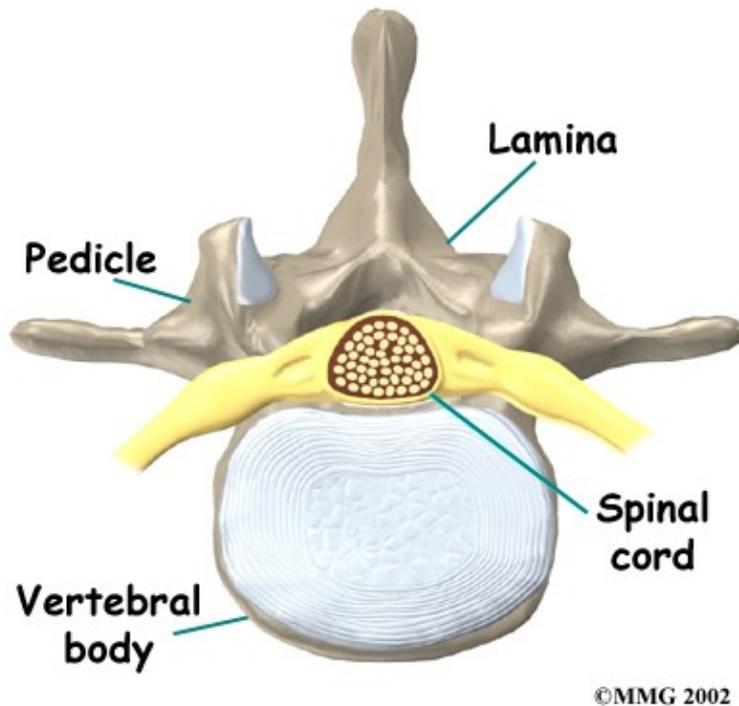

A bony knob projects out at the point where the two lamina bones join together at the back of the spine. These projections, called *spinous processes*, can be felt as you rub your fingers up and down the back of your spine. Each vertebra also has two bony knobs that point out to the side, one on the left and one on the right. These bony projections are called *transverse processes*. The projections in the low back are broader than in other areas of the spine because many large back muscles attach and impart powerful forces on

them.

Between the vertebrae of each spinal segment are two facet joints. The facet joints are located on the back of the spinal column. There are two facet joints between each pair of vertebrae, one on each side of the spine. A facet joint is made of small, bony knobs that line up along the back of the spine. Where these knobs meet, they form a joint that connects the two vertebrae. The alignment of the facet joints of the lumbar spine allows freedom of movement as you bend forward and back.

## Facet Joints



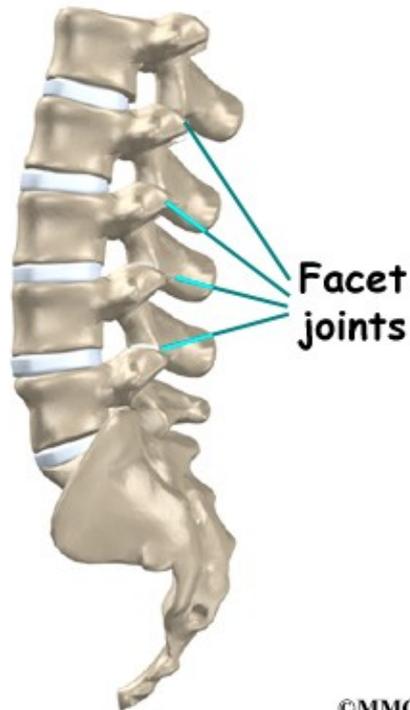

©MMG 2002

The surfaces of the facet joints are covered by articular cartilage. Articular cartilage is a smooth, rubbery material that covers the ends of most joints. It allows the ends of bones to move against each other smoothly, without friction.

## Articular Cartilage



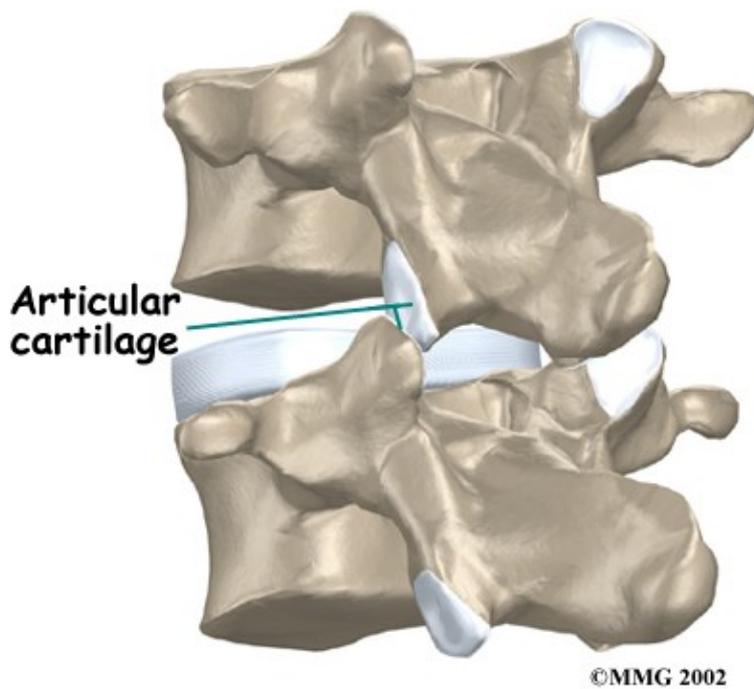

On the left and right side of each vertebra is a small tunnel called a neural foramen. (*Foramina* is the plural term.) The two nerves that leave the spine at each vertebra go through the foramina, one on the left and one on the right. The intervertebral disc (described later) sits directly in front of the opening. A bulged or herniated disc can narrow the opening and put pressure on the nerve. A facet joint sits in back of the foramen. Bone spurs that form on the facet joint can project into the tunnel, narrowing the hole and pinching the nerve.

## Neural Foramen

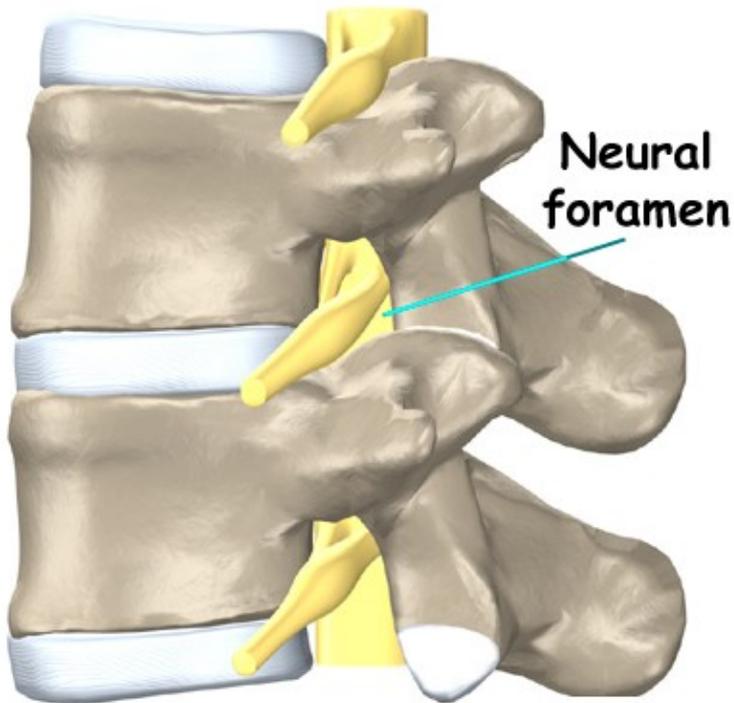

©MMG 2002

## Nerves

The hollow tube formed by the bony rings on the back of the spinal column surrounds the spinal cord. The spinal cord is like a long wire made up of millions of nerve fibers. Just as the skull protects the brain, the bones of the spinal column protect the spinal cord.

## Spinal Cord



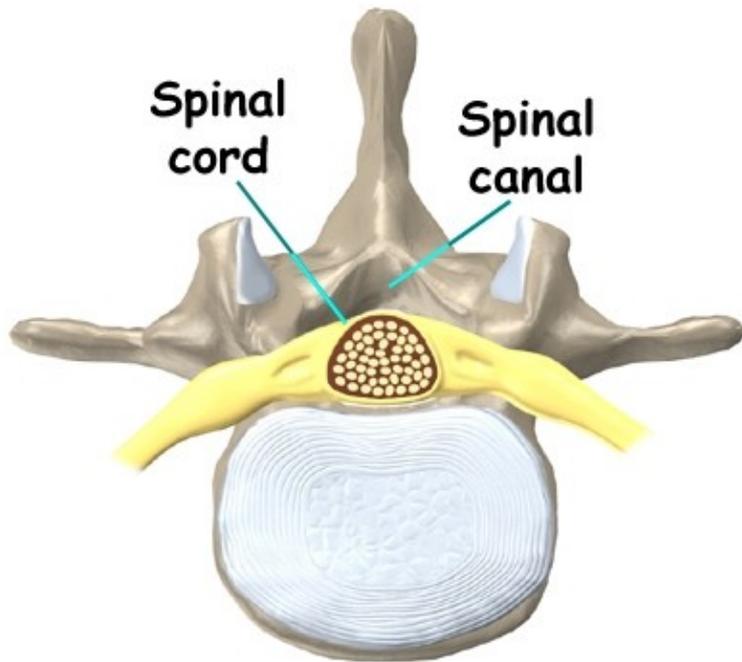

©MMG 2002

The spinal cord extends down to the L2 vertebra. Below this level, the spinal canal encloses a bundle of nerves that goes to the lower limbs and pelvic organs. The Latin term for this bundle of nerves is *cauda equina*, meaning *horse's tail*.

Between vertebrae, two large nerves branch off the spinal cord, one on the left and one on the right. The nerves pass through the neural foramina of each vertebra. These spinal nerves group together to form the main nerves that go to the organs and limbs. The nerves of the lumbar spine (*cauda equina*) go to the pelvic organs and lower limbs.



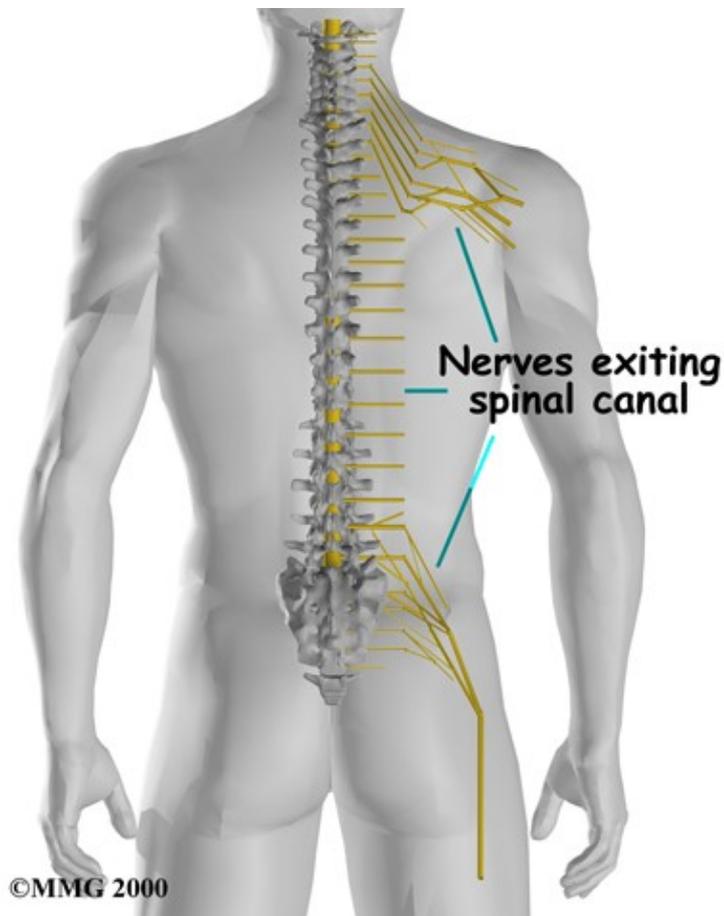

## Connective Tissues

*Connective tissues* are networks of fiber that hold the cells of the body together. *Ligaments* are strong connective tissues that attach bones to other bones. Several long ligaments connect on the front and back sections of the vertebrae. The *anterior longitudinal ligament* runs lengthwise down the front of the vertebral bodies. Two other ligaments run full-length within the spinal canal. The *posterior longitudinal ligament* attaches on the back of the vertebral bodies. The *ligamentum flavum* is a long elastic band that connects to the front surface of the lamina bones (just behind the spinal cord). Thick ligaments also connect the bones of the lumbar spine to the sacrum (the bone below L5) and pelvis.

## Ligaments



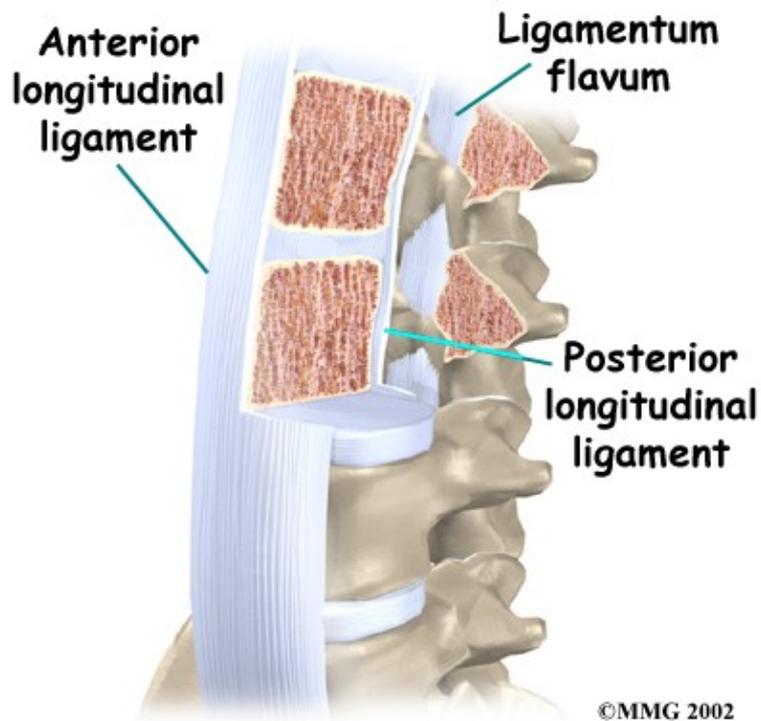

A special type of structure in the spine called an *intervertebral disc* is also made of connective tissue. The fibers of the disc are formed by special cells, called *collagen cells*. The fibers may be lined up like strands of nylon rope or crisscrossed like a net.

An intervertebral disc is made of two parts. The center, called the *nucleus*, is spongy. It provides most of the shock absorption in the spine. The nucleus is held in place by the *annulus*, a series of strong ligament rings surrounding it.

## Two Parts of Intervertebral Disc



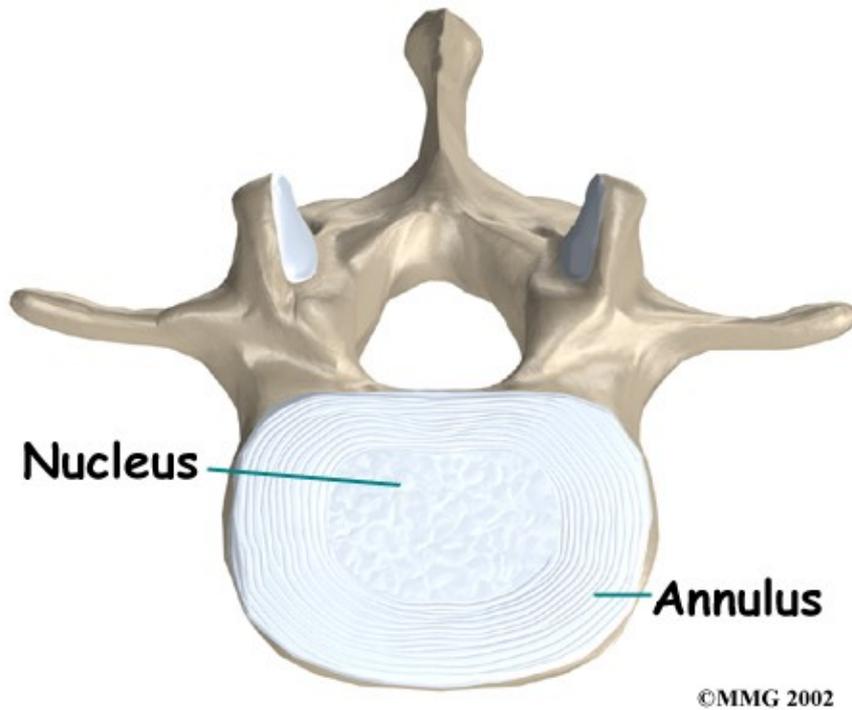

## Muscles

The muscles of the low back are arranged in layers. Those closest to the skin's surface, the superficial layer, are covered by a thick tissue called *fascia*. The middle layer, called the *erector spinae*, has strap-shaped muscles that run up and down over the lower ribs, chest, and low back. They join in the lumbar spine to form a thick tendon that binds the bones of the low back, pelvis, and sacrum. The deepest layer of muscles attaches along the back surface of the spine bones, connecting the low back, pelvis, and sacrum. These deepest muscles coordinate their actions with the muscles of the abdomen to help hold the spine steady during activity.

## Low Back Muscles



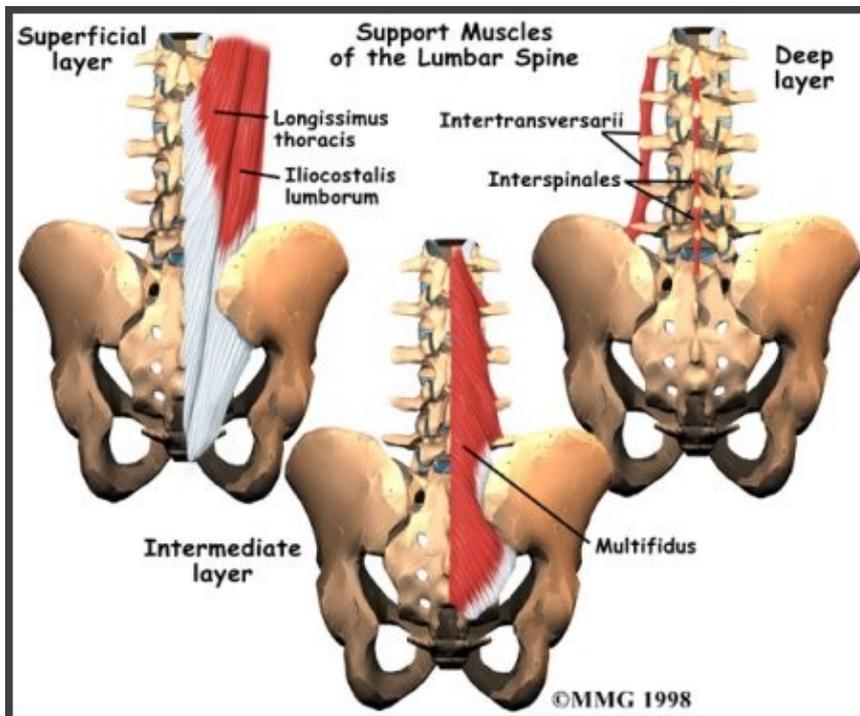

## Spinal Segment

A good way to understand the anatomy of the lumbar spine is by looking at a *spinal segment*. Each spinal segment includes two vertebrae separated by an intervertebral disc, the nerves that leave the spinal column at each vertebra, and the small facet joints that link each level of the spinal column.



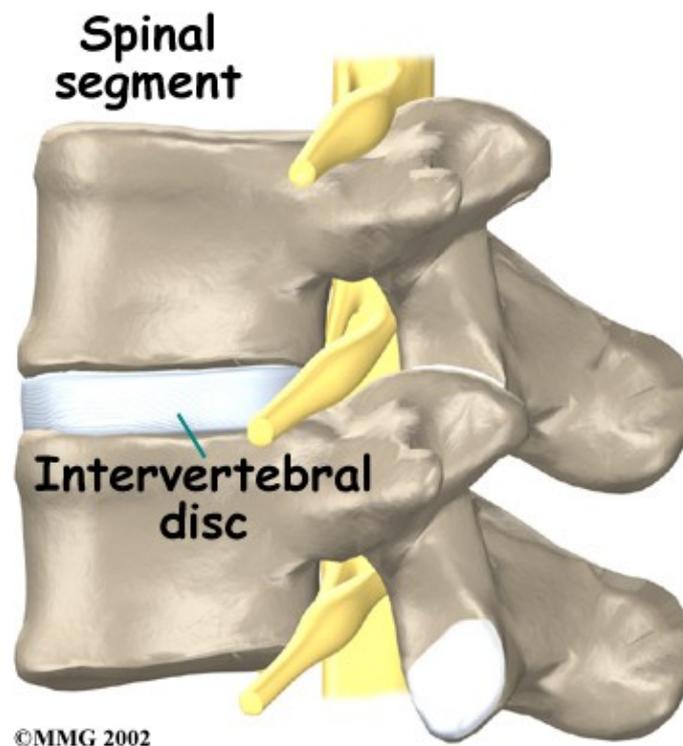

The intervertebral disc separates the two vertebral bodies of the spinal segment. The disc normally works like a shock absorber. It protects the spine against the daily pull of gravity. It also protects the spine during heavy activities that put strong force on the spine, such as jumping, running, and lifting.

The spinal segment is connected by two facet joints, described earlier. When the facet joints of the lumbar spine move together, they bend and turn the low back.

## **Summary**

Many important parts make up the anatomy of the back. Understanding the regions and structures of the lumbar spine can help you be more involved in your health care and better able to care for your back problem.

Portions of this document copyright MMG, LLC.